KAZUISTIKA

- Muž 68 let
- Poslední měsíc dušnost, nechutenství, pobolívání břicha.
- Zhubnul asi 5 kg
- Manželka volala RZP pro celkové zhoršení stavu.
- NSB a subfrenií v normě.



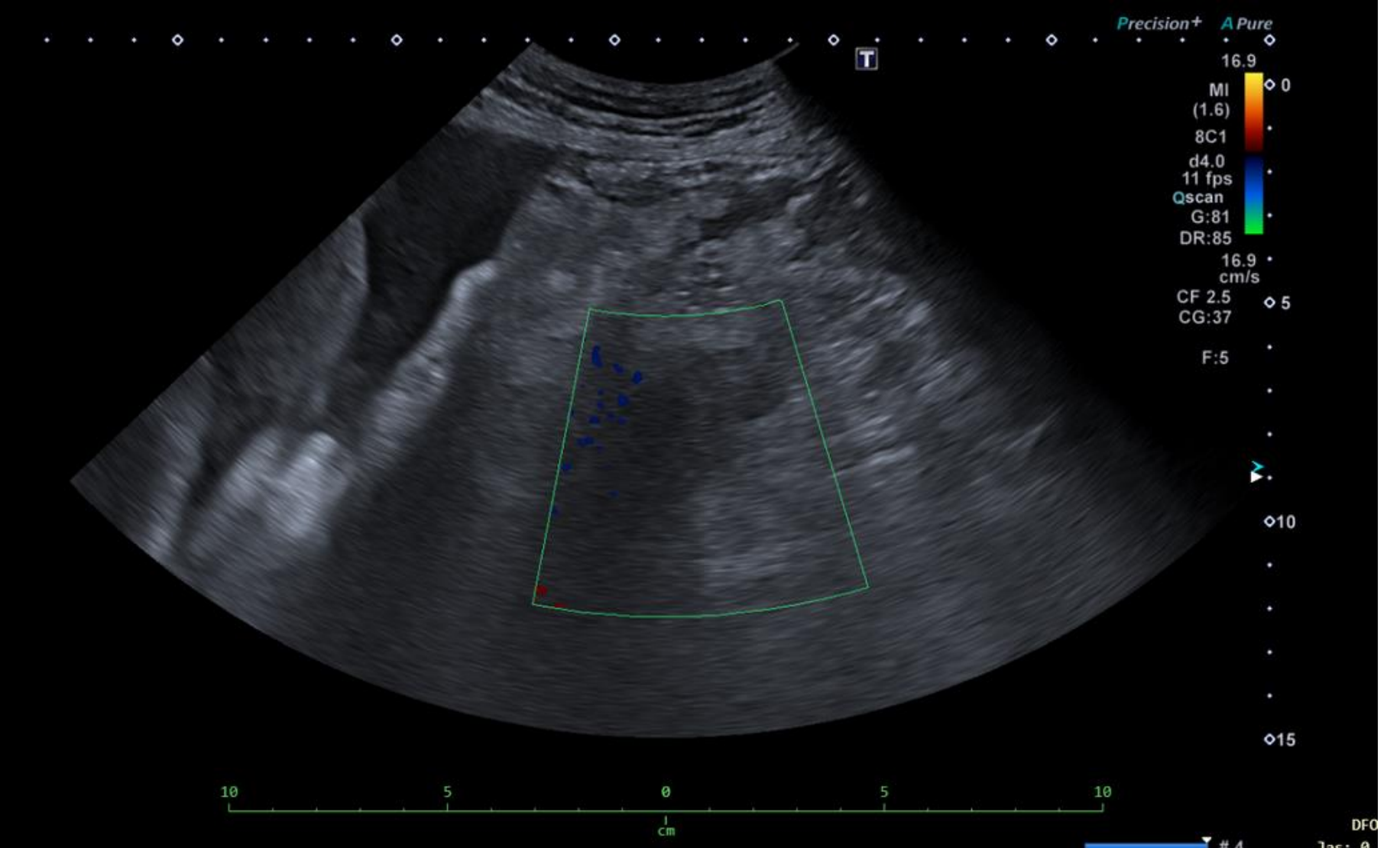

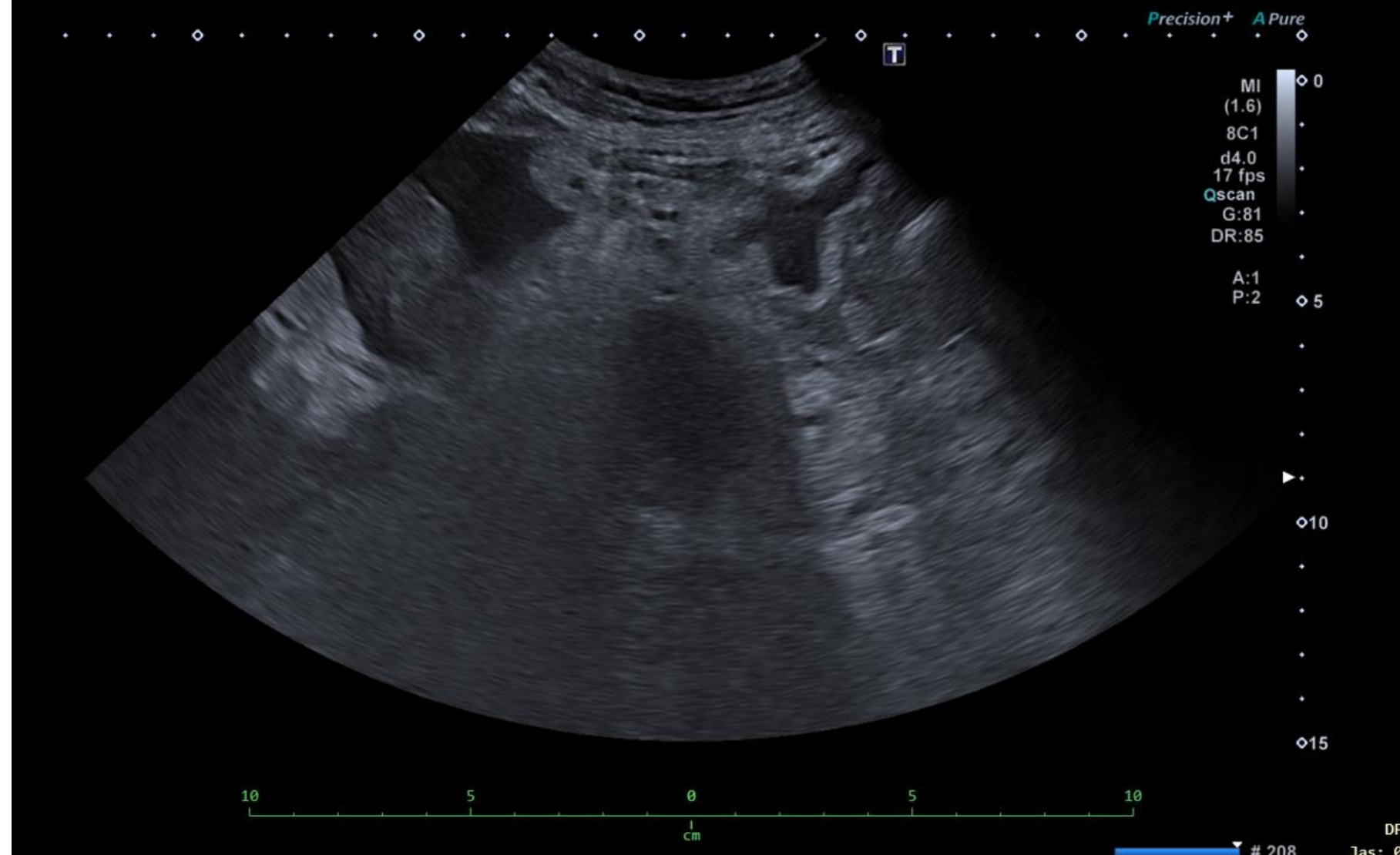

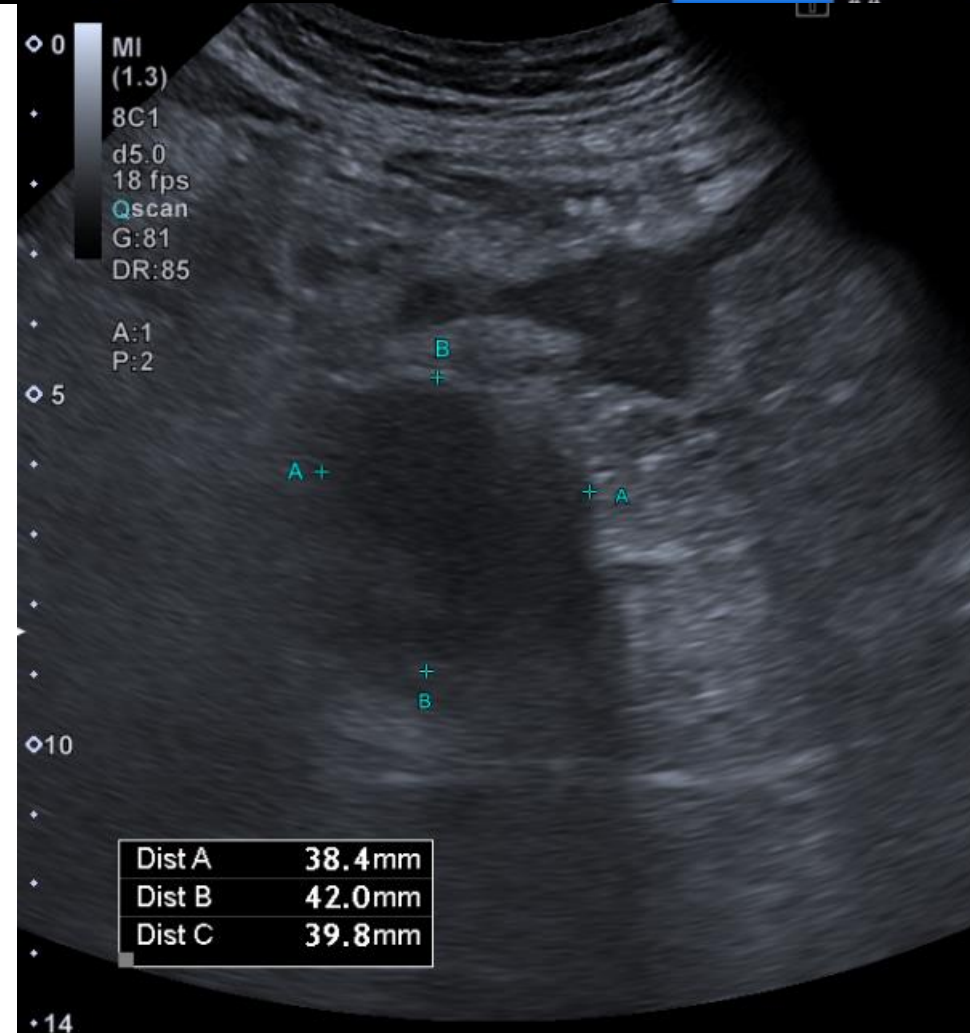

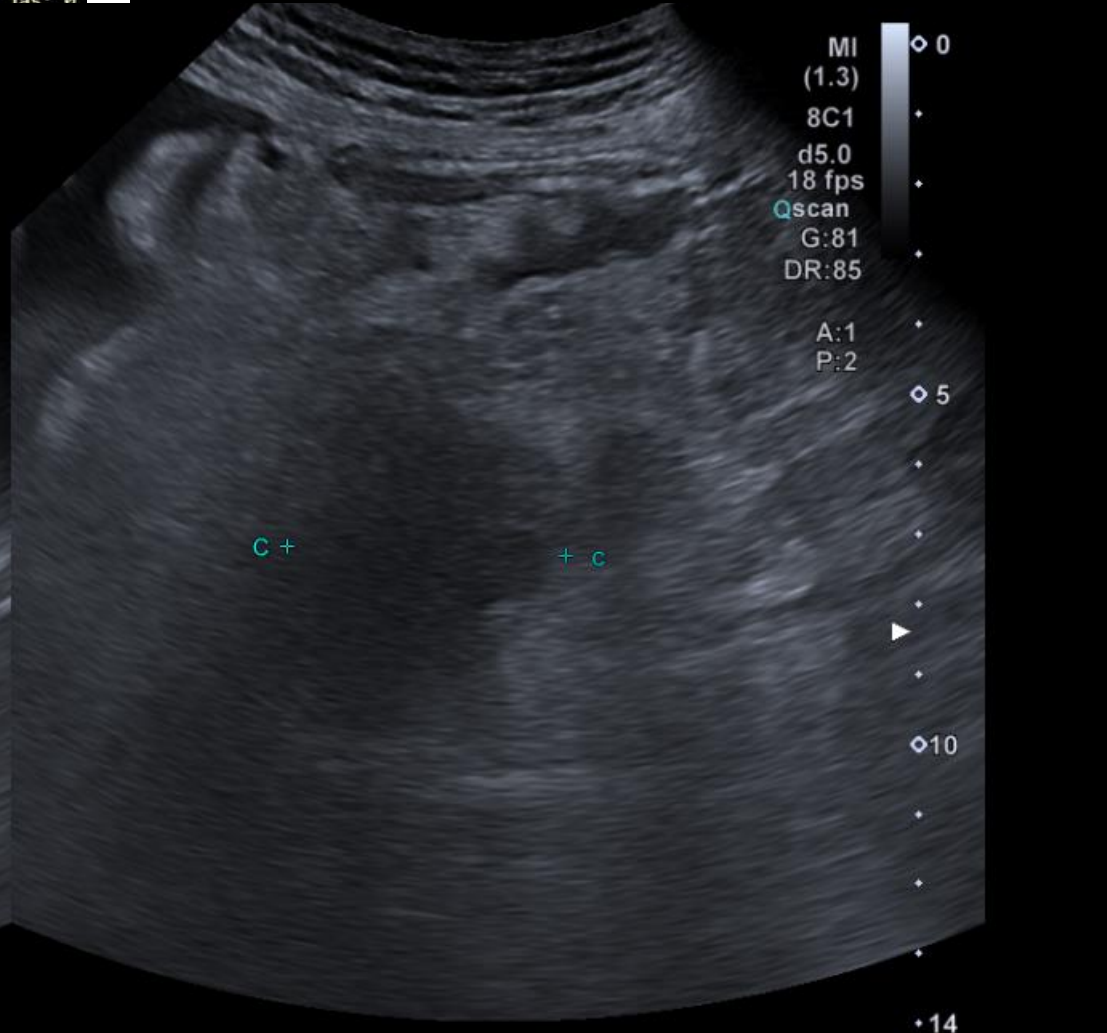

**Útvar v epigastriu
neznámého původu se
slabým Doppl. signálem**





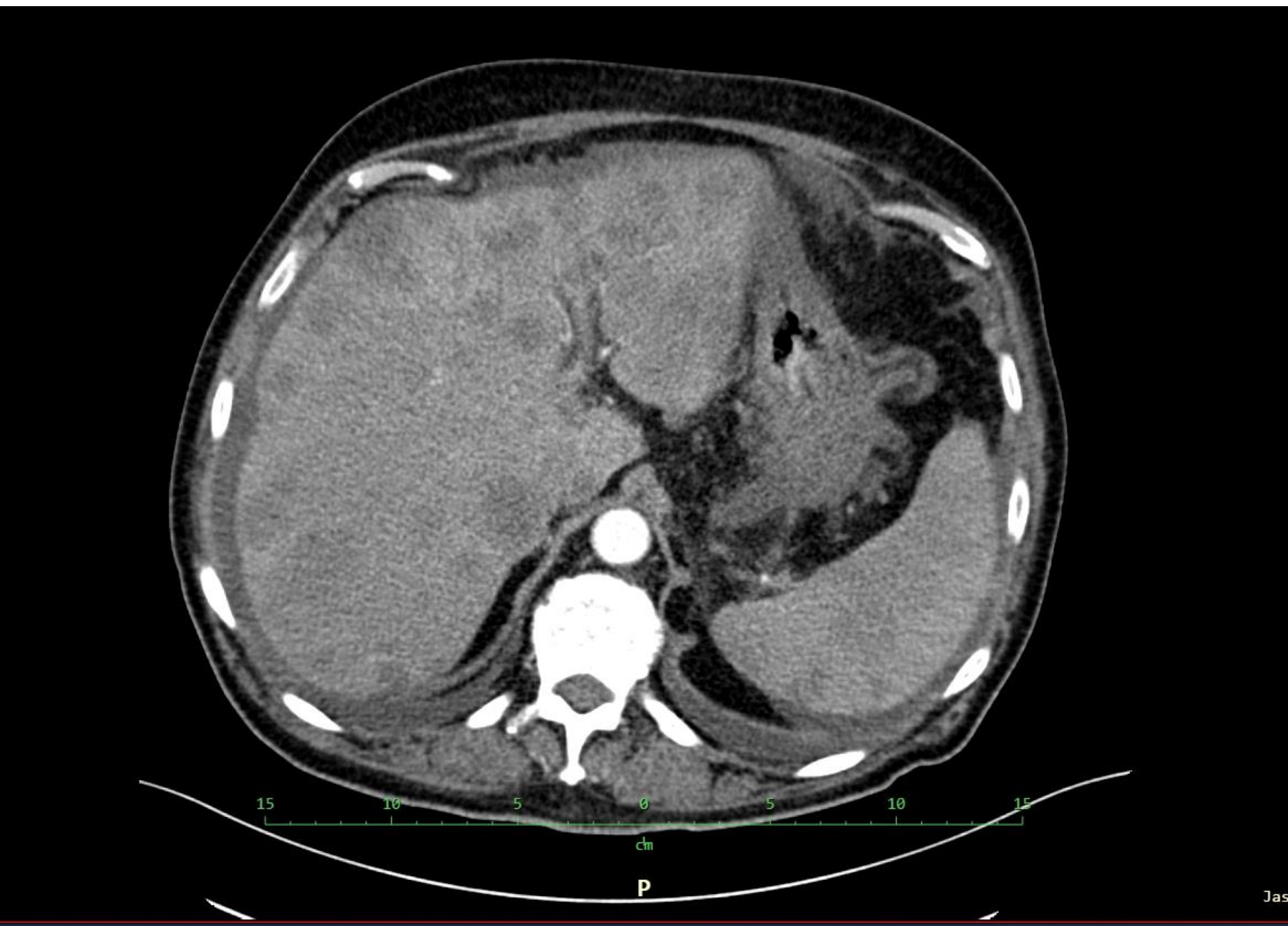

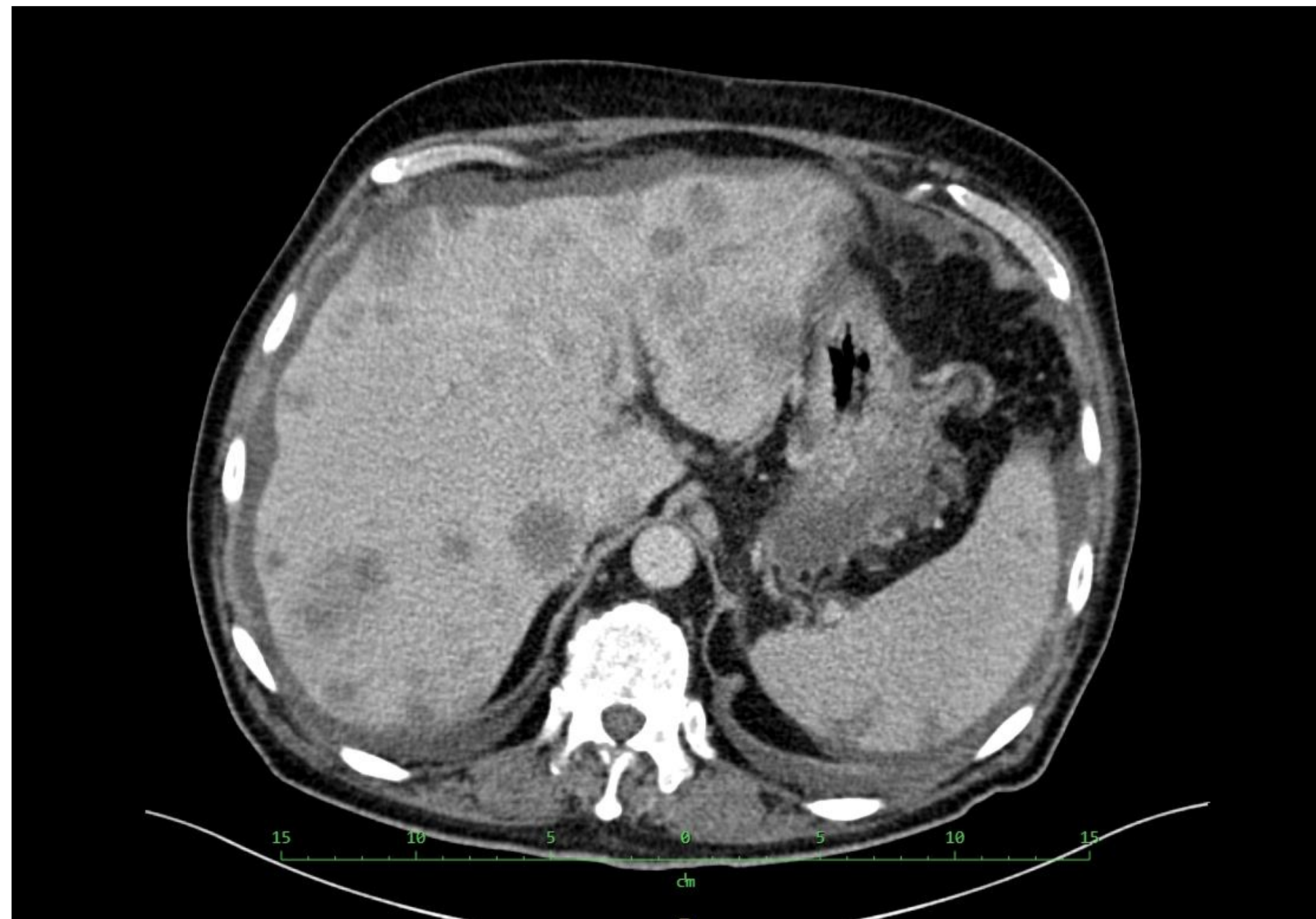

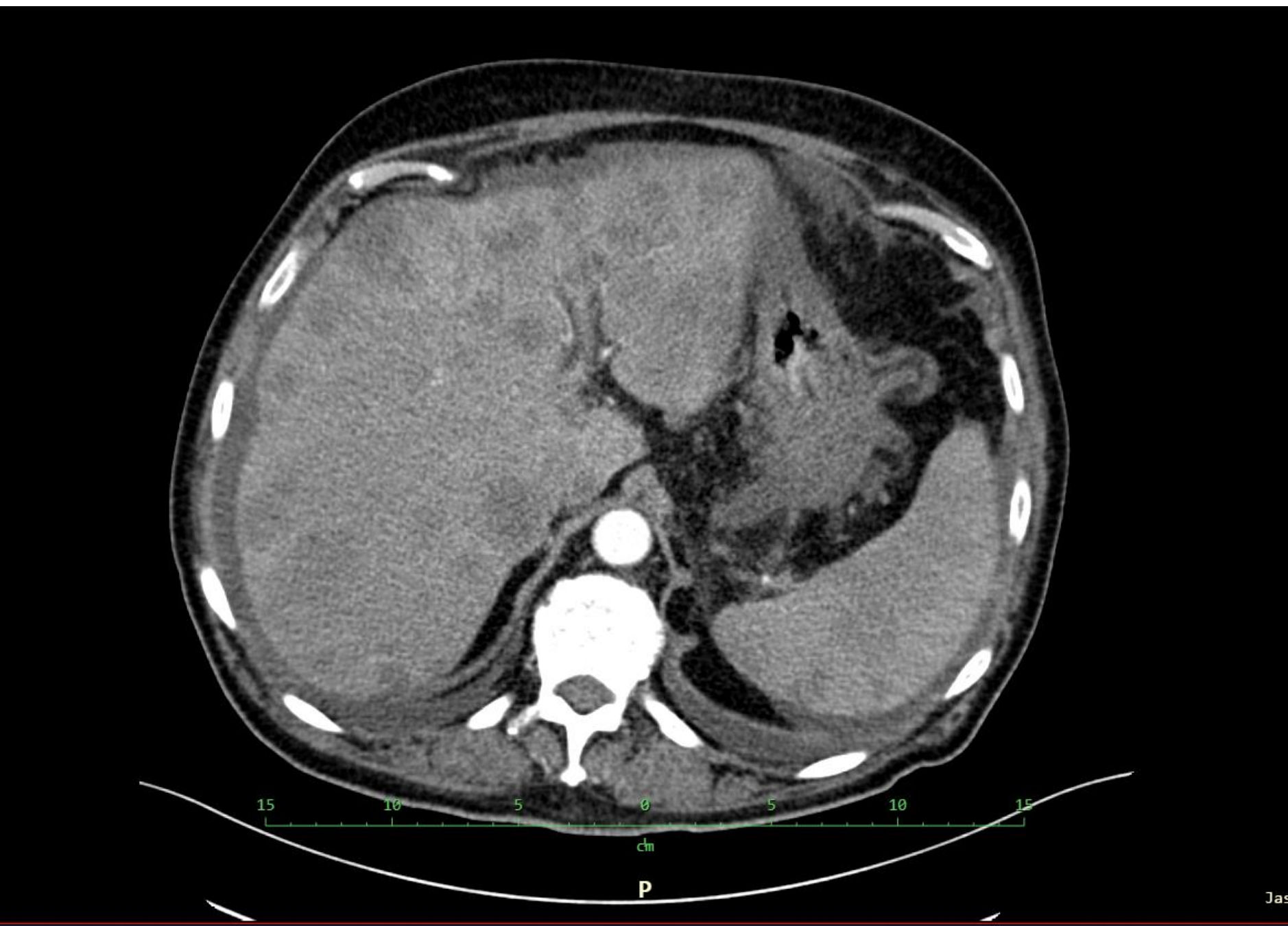

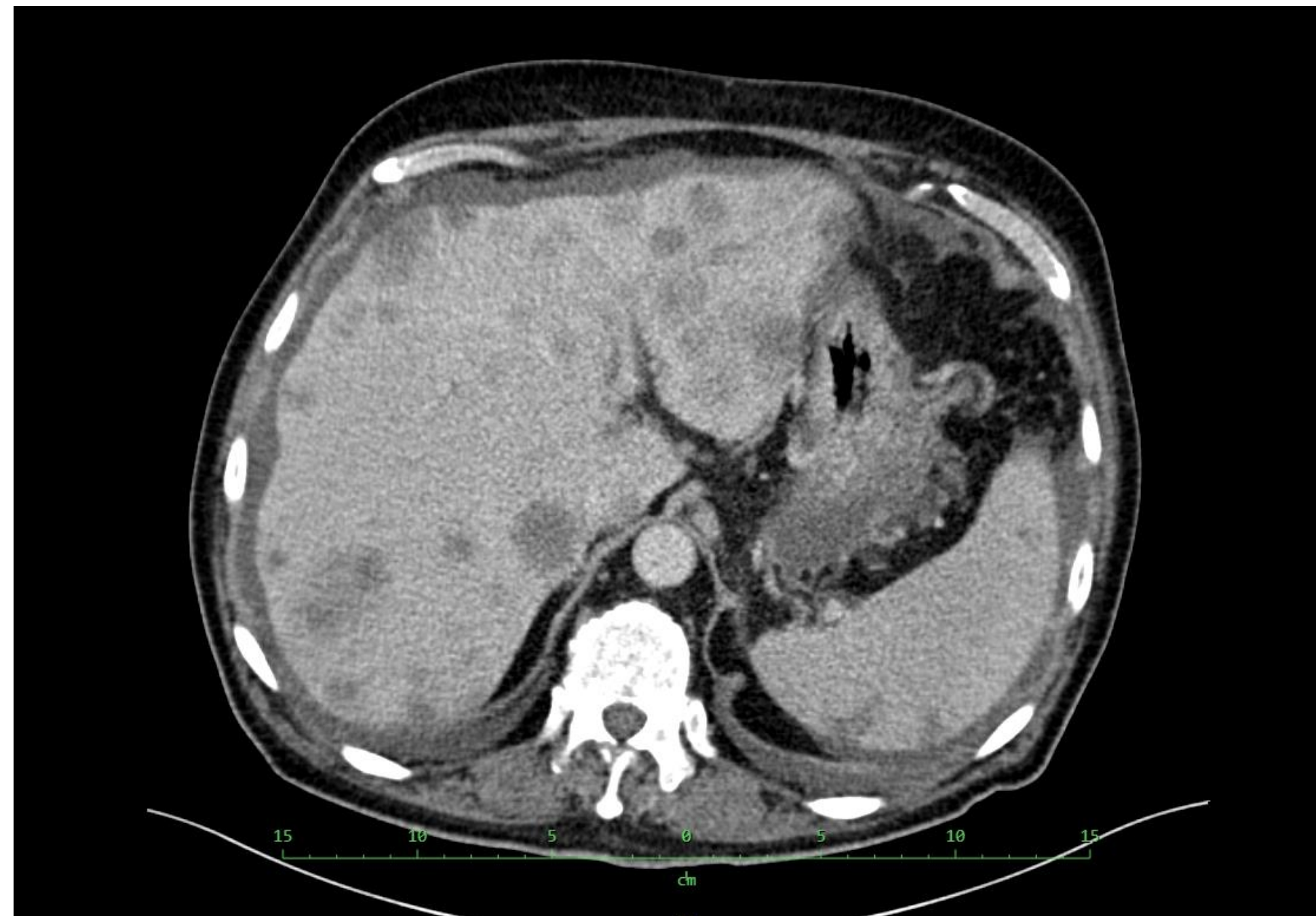

TU expanze těla a kaudy pankreatu s meta postižení jater



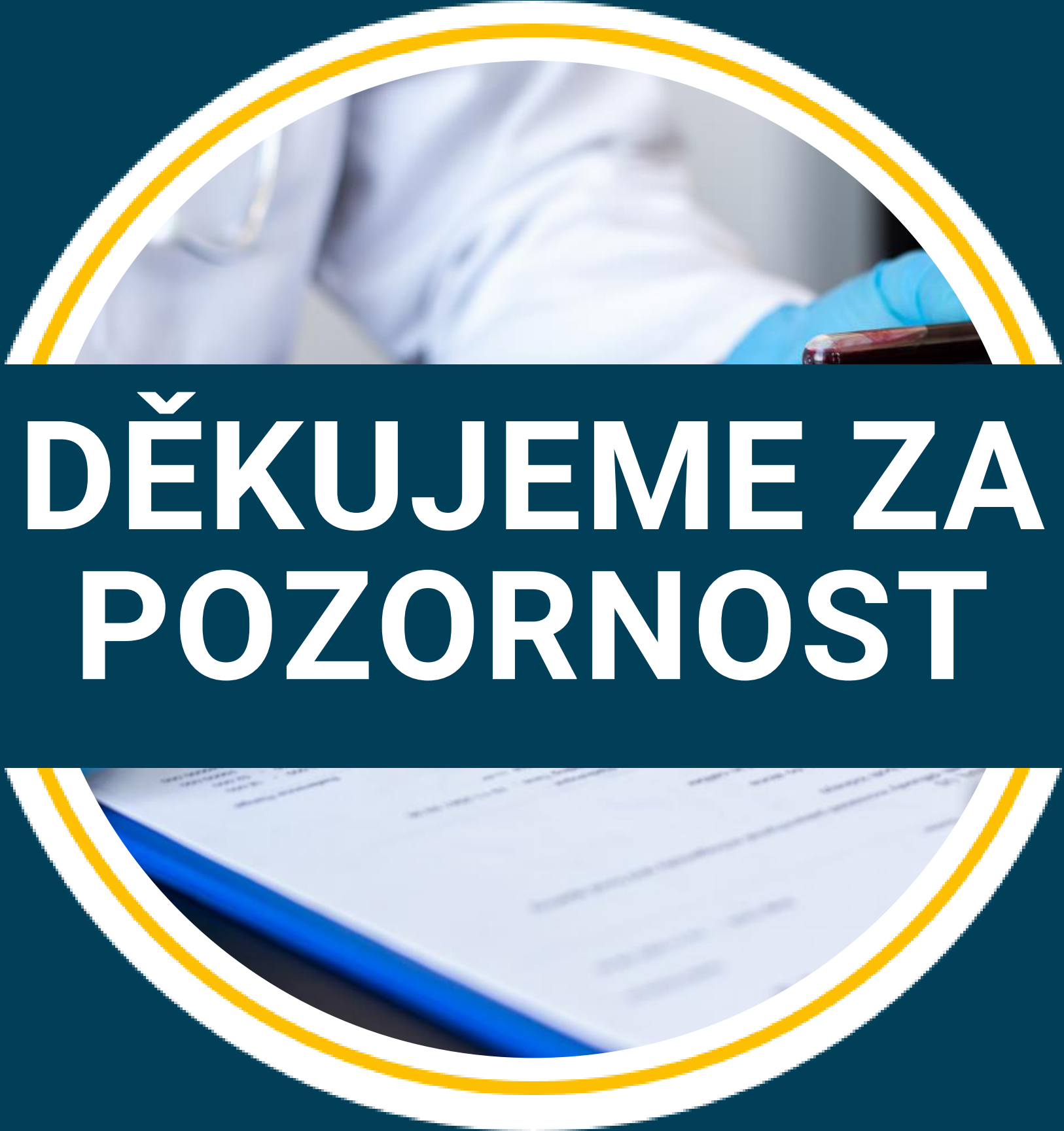

**DĚKUJEME ZA
POZORNOST**
